**FIG. 1A**

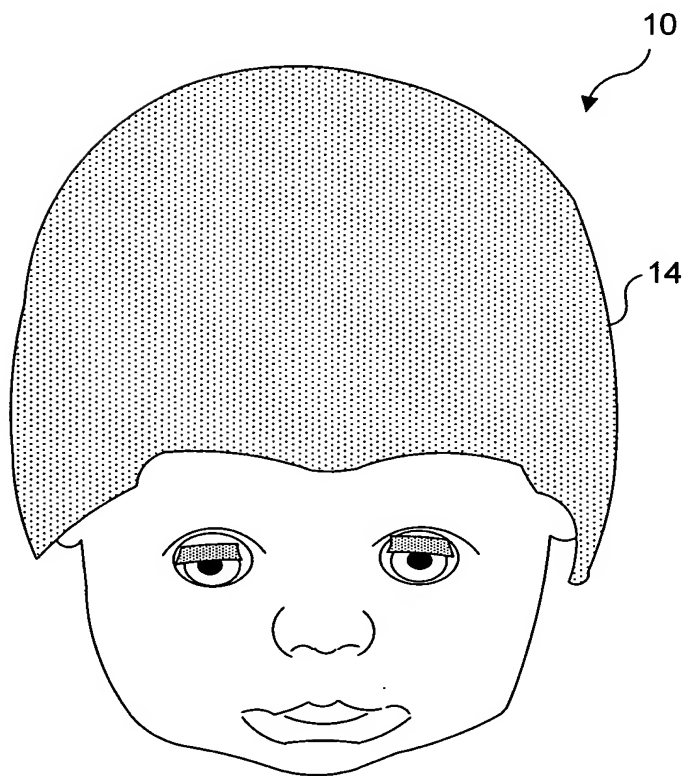

**FIG. 1B**



***FIG. 2A***

NORMAL END-TO-END  
APPEARANCE OF THE  
SAGITTAL AND METOPIC  
SUTURES



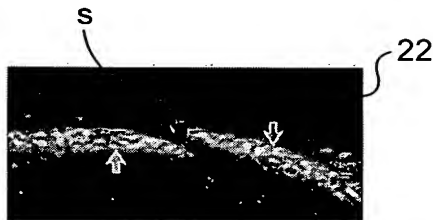

***FIG. 2B***

NORMAL BEVELED  
APPEARANCE OF CORONAL  
AND LAMBDOID SUTURES  
ARROWS=ECHOGENIC BONE

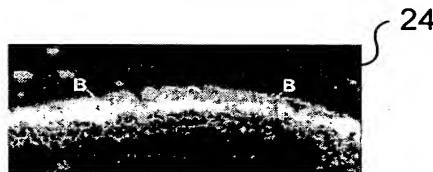

***FIG. 2C***

FUSED SUTURE:  
B=BONE



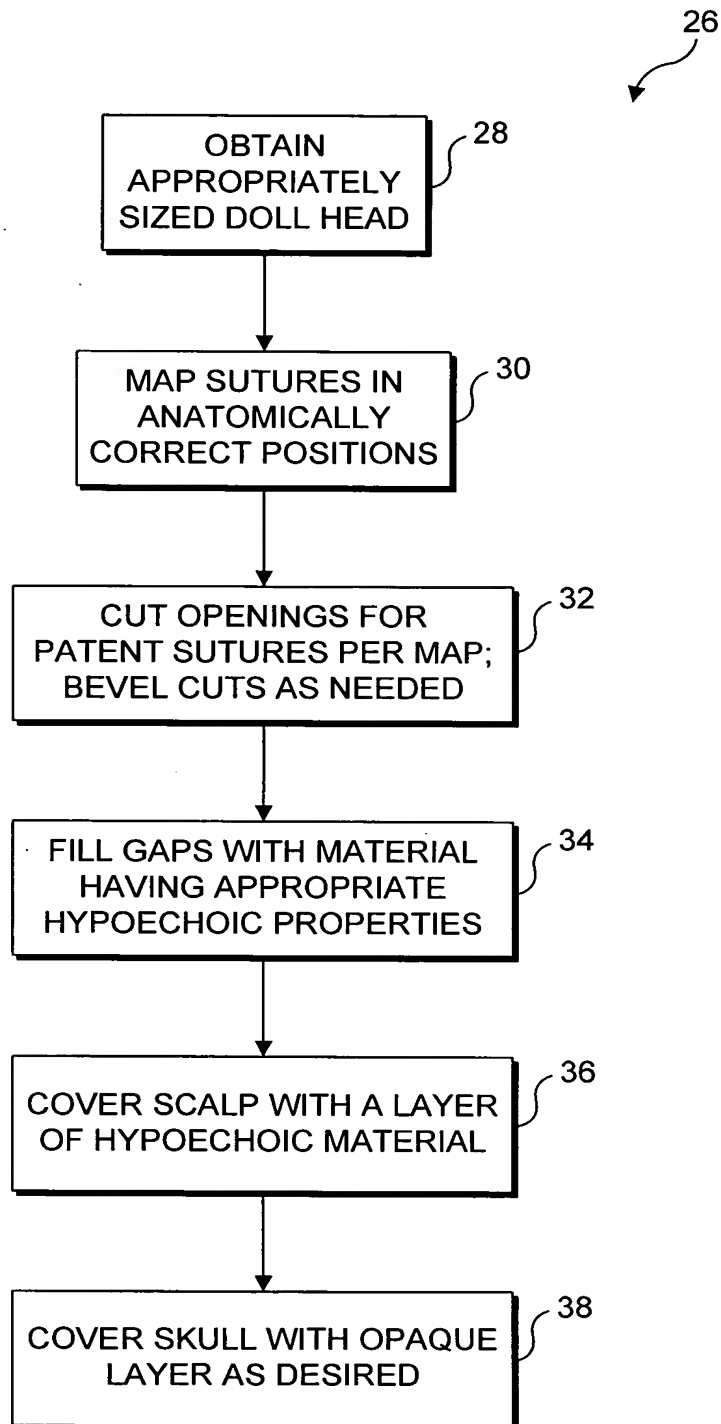

**FIG. 3**



***FIG. 4A***



***FIG. 5A***



***FIG. 4B***



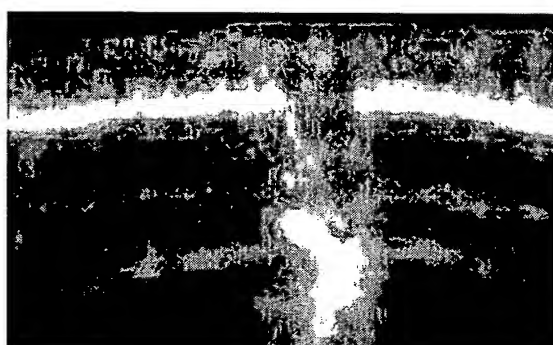

***FIG. 5B***

***FIG. 4C***



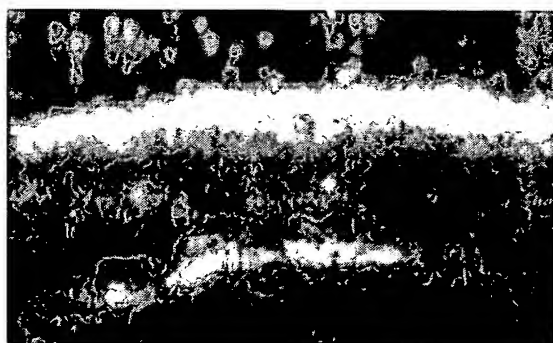

***FIG. 5C***

**FIG. 6**





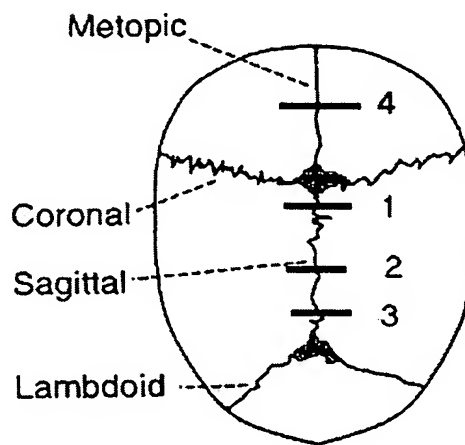

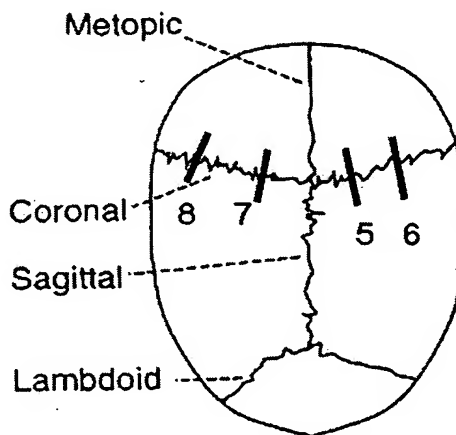

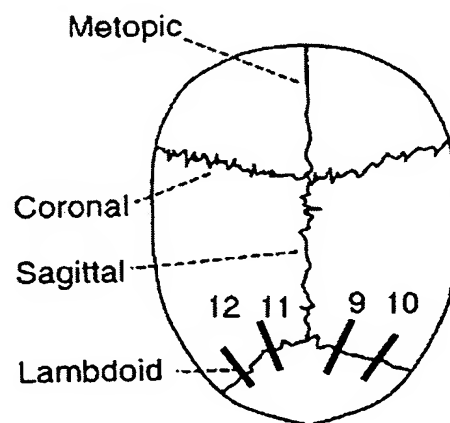

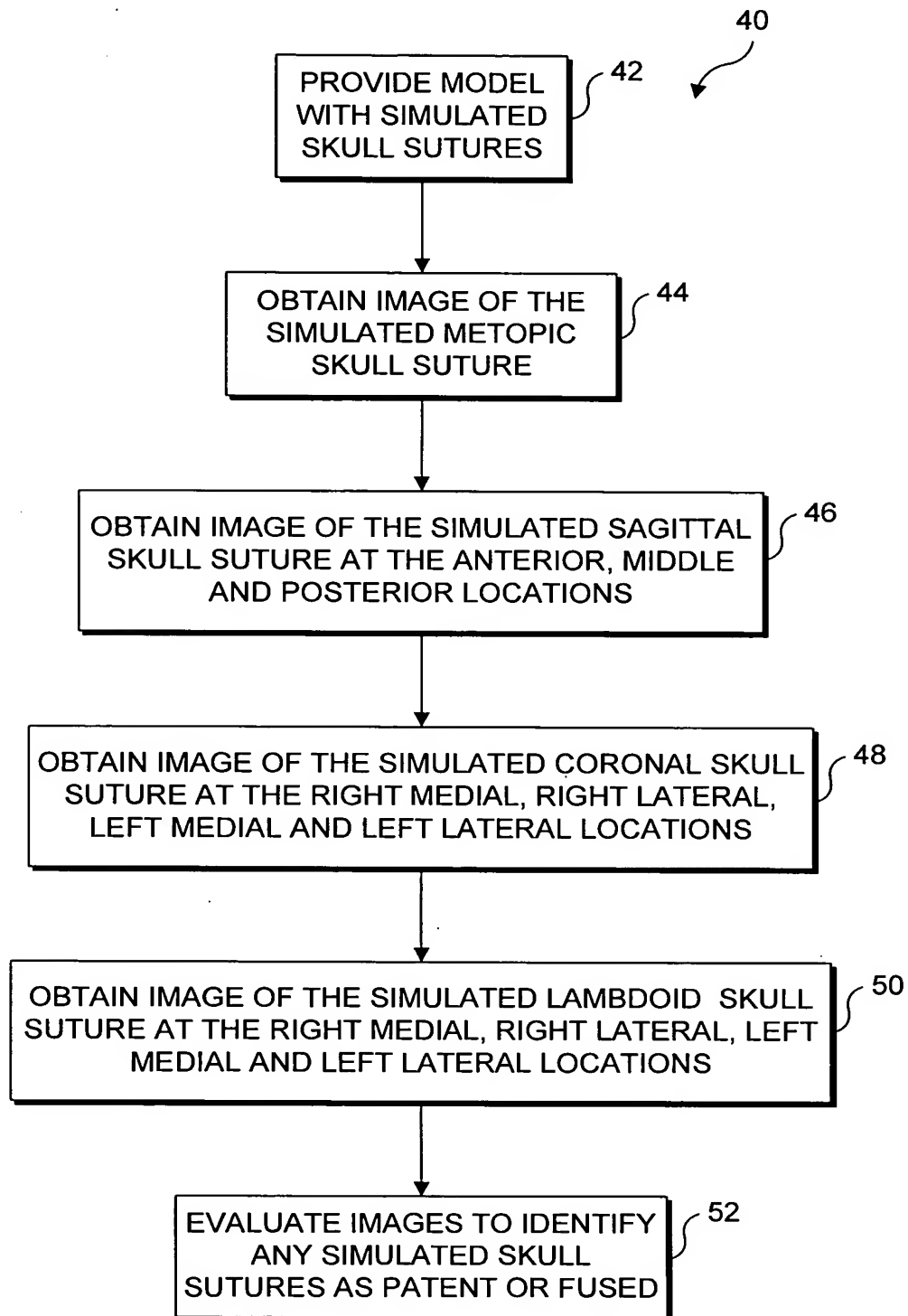

**FIG. 7**